GYNECOLOGIC ENDOCRINOLOGY AND REPRODUCTIVE MEDICINE



Archimetrosis: the evolution of a disease and its extant presentation

Pathogenesis and pathophysiology of archimetrosis (uterine adenomyosis and endometriosis)

Gerhard Leyendecker¹ · Ludwig Wildt² · Matthias W. Laschke³ · Gerhard Mall⁴

Received: 2 March 2022 / Accepted: 27 April 2022 / Published online: 21 May 2022 © The Author(s) 2022

Abstract

Purpose This article presents a novel concept of the evolution and, thus, the pathogenesis of uterine adenomyosis as well as peritoneal and peripheral endometriosis. Presently, no unifying denomination of this nosological entity exists.

Methods An extensive search of the literature on primate evolution was performed. This included comparative functional morphology with special focus on the evolution of the birthing process that fundamentally differs between the haplorrhine primates and most of the other eutherian mammals. The data were correlated with the results of own research on the pathophysiology of human archimetrosis and with the extant presentation of the disease.

Results The term Archimetrosis is suggested as a denomination of the nosological entity. Archimetrosis occurs in human females and also in subhuman primates. There are common features in the reproductive process of haplorrhine primates such as spontaneous ovulation and corpus luteum formation, spontaneous decidualization and menstruation. These have fused Müllerian ducts resulting in a uterus simplex. Following a usually singleton pregnancy, the fetus is delivered in the skull position. Some of these features are shared by other mammals, but not in that simultaneous fashion. In haplorrhine primates, with the stratum vasculare, a new myometrial layer has evolved during the time of the Cretaceous—Terrestrial Revolution (KTR) that subserves expulsion of the conceptus and externalization of menstrual debris in non-conceptive cycles. Hypercontractility of this layer has evolved as an advantage with respect to the survival of the mother and the birth of a living child during delivery and may be experienced as primary dysmenorrhea during menstruation. It may result in tissue injury by the sheer power of the contractions and possibly by the associated uterine ischemia. Moreover, the lesions at extra-uterine sites appear to be maintained by biomechanical stress.

Conclusions Since the pathogenesis of archimetrosis is connected with the evolution of the stratum vasculare, tissue injury and repair (TIAR) turns out to be the most parsimonious explanation for the development of the disease based on clinical, experimental and evolutionary evidence. Furthermore, a careful analysis of the published clinical data suggests that, in the risk population with uterine hypercontractility, the disease develops with a yet to be defined latency phase after the onset of the biomechanical injury. This opens a new avenue of prevention of the disease in potentially affected women that we consider to be primarily highly fertile.

Keywords Endometriosis · Adenomyosis · Archimetrosis · Pathogenesis · Primate evolution · Primary dysmenorrhea · Tissue injury and repair

Introduction

The essential aspects of a new view of the pathogenesis and pathophysiology of endometriosis have been presented in several publications by us since the mid-1990s of the last

□ Gerhard Leyendecker gerhard.leyendecker@t-online.de

Extended author information available on the last page of the article

century [1–7]. It is the notion that in spontaneously occurring endometriosis and adenomyosis, ongoing muscular activity of the uterus [5, 8–11], especially during an ovulatory, non-conceptional cycle, leads to self-injury (autotraumatization) and a healing process (tissue injury and repair; TIAR) [4, 5, 12] of uterine structures and parallel or subsequent dissemination of viable basal endometrial (archimetral) tissue fragments and stem cells (endometrial, ESC or archimetral, ASC), or archimetral progenitor cells,



via the tubes into the abdominal cavity and via the vascular system into the periphery of the body [9, 13–15]. At these extra-uterine sites, biomechanical mechanisms of injury and repair [4, 5] are also operative and maintain the proliferative process.

The prevalence of primary dysmenorrhea as a clinical sign of uterine hypercontractility amounts to 50–60% of all young women [7, 17, 18]. However, menstrual bleeding has been very infrequent in the population of young women that drove reproduction for millions of years [7]. Thus, the potentially destructive effect of uterine hypercontractility, as observed today in many non-conceptual cycles, did rarely occur and, therefore, had no impact on reproductive biological evolution. In the human, the stratum vasculare constitutes the main muscular layer of the uterus and the contraction of this layer presumably causes primary dysmenorrhea [3, 5, 19–21].

Endometriosis is also described in subhuman haplorrhine primates exhibiting spontaneous decidualization followed by menstruation in non-conceptive cycles [22, 23]. The Haplorrhini separated from the Strepsirrhini with a common primate ancestor before the Cretaceous–Paleogene boundary (K–T boundary) [24]. Therefore, the assumption has to be made that auto-traumatization by hypercontractility is presumably also operative in all anthropoids.

While it is well known that the myometrium of most placental mammals is composed of two myometrial layers [25, 26], the inner circular and the outer longitudinal layer, there is no direct information available on the myometrial structure in subhuman primates. It is very similar or even the same in all haplorrhine primates (Fig. 1). The exact knowledge, however, is of enormous importance for the understanding of the evolution of the haplorrhine primates in general [27] and the pathogenesis of archimetrosis in particular.

We suggest replacing the terms endometriosis and adenomyosis by the more comprehensive term 'archimetrosis', because we are dealing primarily with a disease of the archimetra [2, 6, 7, 13, 20] as well as proliferation of ASC

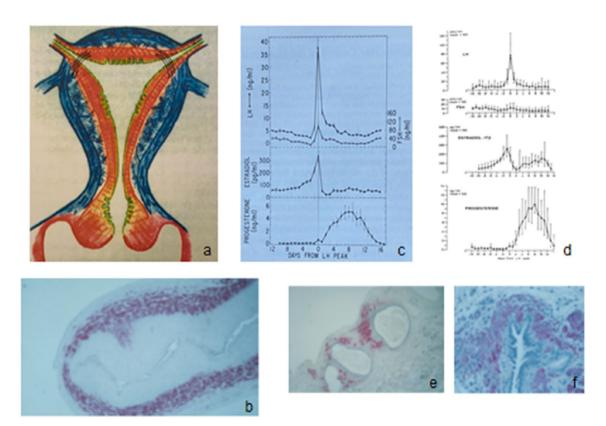

Fig. 1 a Schematic depiction of the haplorrhine primate uterus (modified from [16]). Archimetra: *Paramesonephric (Müllerian) origin*; epithelial endometrium (green); stromal endometrium (orange); stratum subvasculare (orange) with predominantly circular muscle fibers. Function: peristalsis and antiperistalsis. The archimetra is the adult representation of the primordial uterus. Neometra: *non-Müllerian origin (blue)*. Stratum vasculare (three-dimensional short muscular bundles with circular bundles around the intramural part of the tubes). Function: concentric contraction, hydrostatic pressure. Stratum sup-

ravasculare (with predominantly longitudinal fibers): function: fixation of the uterus to the pelvis. **b** The primordial uterus in the 27th week of pregnancy. Pituitary gonadotropins (LH, FSH) and ovarian steroids (estradiol and progesterone) in **c**. The rhesus monkey menstrual cycle (modified from [136]), **d** the human female menstrual cycle (modified from [227]). **e**, **f** Peritoneal archimetrotic lesions: Being composed of all tissue structures of the archimetra (epithelium, stroma and metaplastic myometrium), they can be considered as archimetral ("Müllerian") organoid structures (modified from [15])



and progenitor cells (genitoblasts) [15, 27–29] at the sites of primary lesions and parallel and subsequent trans-tubal [30] and vascular dissemination into the abdominal cavity and to the body periphery, respectively [15]. Archimetrotic foci within and outside the uterus are considered as archimetral (Müllerian) organoid structures that are composed of all the tissue elements of the primordial uterus [6, 7, 15, 31–33] (Fig. 1).

There is no doubt that non-conceptional cycles, uterine hypercontractility [1, 5, 15], spontaneous decidualization [23, 34], and menstruation constitute central aspects in the pathophysiology of the disease process. These phenomena have to be discussed in a broad evolutionary, primatological, historical, sociological and clinical context to be fully understood.

Material and methods

Concept

The pathogenesis of spontaneous archimetrosis (uterine adenomyosis and endometriosis) is unknown. This work is based on own previous results and therefore on the premise that archimetrosis is caused by tissue injury and repair (TIAR). It is aimed to corroborate this concept and elucidate the pathogenesis of the disease.

Methods

An extensive search of the literature on primate evolution was performed. This included comparative functional morphology. Special emphasis was laid on the evolution of the birthing process that fundamentally differs between the haplorrhine primates and at least most of the other eutherian mammals. The data were correlated with the results of older and recent research on the pathophysiology of human archimetrosis and with the extant presentation of the disease.

Historical overview and state of research

The honor of having rendered the first detailed description of the disease under discussion goes to Karl von Rokitansky [35–38]. At his time the term 'sarcoma' did not have the connotation of a malignant tumor [39–42].

About 30 years later, Friedrich von Recklinghausen [43, 44] and Wilhelm Alexander Freund [45] resumed the clinical and morphologic workup of these tumors, which they termed adenomyomas of the uterus.

Wilhelm Alexander Freund had the reputation as a brilliant gynecologic surgeon and was the first to publish a systematic and reproducible method of abdominal hysterectomy

[46]. He realized that some of the benign uterine tumors he often was confronted with differed in many respects, both, clinically and morphologically, from uterine fibroids. He felt that he was dealing with a new, hitherto undefined gynecologic disease entity. He was able to make the correct diagnosis preoperatively and invited von Recklinghausen [44] into the operation theater during the operation of such a patient to demonstrate the *situs* and hand over the specimen for pathological workup [45].

As documented by their published cases, they were confronted with the full spectrum of the clinical picture of archimetrosis. It ranged from uterine tumors, foci on the pelvic floor, the uterine serosa and peritoneum, to ovarian tumors that, when ruptured, emptied "chocolate-colored" fluid [45]. Clinically, the patients presented with lower abdominal tumors of greater or lesser size, accompanied by pain, bleeding disorders and secondary sterility as the predominant symptoms. But primary sterility was also frequently observed. The triad of symptoms of endometriosis (archimetrosis), such as pain, bleeding disorders and sterility, was for the first time formulated by Freund [45].

It was Tomas S. Cullen [47] who was able to demonstrate a continuity of the glandular elements of the adenomyomas with the endometrial surface of the uterine cavity and that therefore these tumors were derived from the paramesone-phric (Müllerian) ducts. He was familiar with the controversy between Recklinghausen's Wolffian duct hypothesis [43, 44] and the Müllerian duct hypothesis advocated mainly by Kossmann [37, 44, 48]. His first monograph entitled "Adeno-Myoma des Uterus" [49] was part of a 'Festschrift' for Johannes Orth of Göttingen, which he later extended into the English version [50]. In his review paper [51], he summarized the results of his many years of study of adenomyomas and their spread into the body.

The broad clinical and scientific interest in the adenomyoma of the uterus at the end of the nineteenth century [44, 47, 51] was the starting point for the still ongoing research on the pathogenesis and pathophysiology of 'endometriosis'. Against this background, it is astounding that Sampson [37, 52] made the bold remark that uterine adenomyosis had no pathogenetic connection whatsoever with endometriosis [30]. This had an enormous (worldwide) impact on the perception of the disease [53, 54] and further research, which was recently mainly directed in identifying abnormalities in the "omics" (proteinomics, genomics, epigenomics) of endometrium of affected women [55–68] in comparison to normal endometrium. These are, in our opinion, secondary phenomena to the primary and evolutionarily highly conserved physiological process of tissue injury and repair (TIAR) [4, 6, 12, 69, 70] taking place at the level of the uterus.

Sampson's concept of transtubal dissemination of cells and fragments of menstrual debris is widely accepted. His theory of simple retrograde menstruation causing



endometriosis was only later questioned by the finding that transtubal flow of blood into the peritoneal cavity was apparently a physiological phenomenon [71, 72], which was immediately refuted by experimental data [73]. Philipp and Huber [74] came to the conclusion that the cells that cause endometriosis by transtubal transmission must come from deeper layers of the endometrium, rather than the functionalis shed during menstruation. A surprisingly modern aspect was presented by De Snoo [27], in that only cells that were involved in embryogenesis of the Müllerian ducts and in the regeneration of the endometrium after pregnancy could have the potential of causing endometriosis. He termed these cells 'genitoblasts'.

In addition, Robert Meyer [75] criticized the term endometriosis, because it omitted the fact that all endometriotic lesions are composed of all Müllerian duct morphological elements, such as endometrial epithelium, stroma and metaplastic myometrial cells [15, 32, 33] (Fig. 1).

The original view that endometriosis and adenomyosis constitute a nosological entity, however, was not completely abandoned [36, 52, 74, 76–78] and was re-enforced by our own and other studies [2, 4, 5, 9–11, 13–15, 79–83].

Endometriosis (archimetrosis) in subhuman primates, anatomically and clinically, appears to be identical to the human disease and there is no evidence for suspecting a pathophysiological difference [84]. Furthermore, the disease goes far back into primate evolution.

Results and discussion

Spontaneous archimetrosis has been described in subhuman primates [85, 86]. Meanwhile, archimetrosis has been found in all Great Apes, Old World and New World monkeys [87–94]. A high prevalence of archimetrosis is observed in primates kept in captivity and prevented from reproduction [95].

The separation of the rhesus monkeys from the main stem line leading to Homo took place about 25 million years ago, and that of the New World monkeys about 35–45 million years ago. The latter probably came through drafting on vegetation islands in the course of the continental drift and low sea levels from Africa to South America [96, 97].

This allows the conclusion that morphological, structural and functional predispositions for the development of archimetrosis were presumably already present in all Anthropoidea (haplorrhine monkeys). These primates menstruate following spontaneous decidualization in nonconceptive cycles. Thus, on the basis of present knowledge spontaneous archimetrosis constitutes an anthropoid primate disease. In this regard, data are lacking with respect to other known menstruating non-primate species, such as the spiny

mouse (Acomys cahirinus), chiroptera and the elephant shrew (Elephantulus myurus) [98–101].

The myometrium in Glires and Ferungulata

In the Ferungulata and the Glires, the myometrium is composed of two layers [102]. While the inner layer with circular (Müllerian) fibers subserves the ancestrally old peristaltic and anti-peristaltic functions of gamete and embryo transport [103], the outer longitudinal layer serves to support the forces for expulsion of the fetus or fetuses [13, 20]. Muscular connections between the two layers have been described in mice. They are thought to serve signal transduction and the synchronization of peristaltic contractile activity of both layers during delivery and, in the immediate postpartum period, for reduction of uterine blood minute volume that is increased in all placentals during and particularly at the end of pregnancy [104, 105].

Glires, such as the rabbit, which, like haplorrhine primates, have ancestral hemochorial implantation [106], can bleed profusely during delivery. Ferungulata have replaced ancestral hemochorial in favor of epitheliochorial (Ungulata) and endotheliochorial (Carnivora) implantation [102]. They do not bleed or only show some sanguinolent secretion after the expulsion of the afterbirth. In all placentalia, uterine contraction postpartum provides the conditions for the onset of efficient and permanent hemostasis by blood clotting [107].

The shape and the myometrial composition of the uterus in menstruating non-human species

Menstruating higher mammals, such as the Old and New World monkeys, ovulate spontaneously and have a hemochorial implantation. Usually they have a uterus simplex. This also applies to the menstruating chiroptera with one exception [98, 99, 108]. The spiny mouse and the elephant shrew have a bicornuate uterus [23, 100, 101]. Menstruating mammals usually give birth to singletons [102, 109]. Exceptions to this are the spiny mouse and elephant shrew with two to four newborns.

Through the analyses of menstruating mammals, it is hoped to obtain suitable animal models for the study of human reproductive diseases, such as endometriosis and early pregnancy loss [34, 101, 110]. Although the gross forms of the uteri (uterus simplex versus bicornuate uterus) are generally well described, no information is available on the myometrial structure of the uterus in these animals. Surprisingly, this holds also true for the myometrial composition of the uterus in subhuman primates, although they are intensively discussed as animal models for the study of archimetrosis [111–115].

Thus, the exact knowledge of the myometrial structure in subhuman primates and how and why it evolved is lacking.



With respect to the evolution of spontaneous archimetrosis, an analysis of the myometrial functional structure of subhuman primates and their evolution appears to be an important research desiderate.

The composition of the myometrium in the human female

There is largely consensus on the three-layered nature of the human myometrium: the stratum subvasculare, vasculare and supravasculare [116, 117]. However, in the Anglo-American literature, Kreitzer's terminology is usually not used [116–120]. The layers are named according to the predominant course of their fibers such as 'criss-cross' for the stratum vasculare. The functional significance of this specific fiber course of the stratum vasculare is apparently not widely appreciated.

Wetzstein [19] was the first to point out that, due to its composition of short muscular bundles, the stratum vasculare does not contract peristaltically, such as the other layers, but contracts in a concentric fashion in toto. Thus, during a concentric contraction the pressure increases within the entire uterine cavity.

In women, the main mass of the myometrium consists of the stratum vasculare, while the stratum supravasculare is largely regressed, as shown by magnetic resonance diffusion tensor imaging [21] (Fig. 2). This study also revealed an important structural detail of the stratum vasculare that may contribute to the delay between onset of the potential archimetral injury and the manifestation of the peritoneal disease [121, 122]: the short bundles of the stratum vasculare

Fig. 2 Magnetic resonance diffusion tensor imaging of the nonpregnant human uterus. A The stratum supravasculare with the fused Müllerian ducts displaying predominantly circular fibers. B The stratum supravasculare with longitudinal fibers (blue). C Aa composite of A plus B with the stratum vasculare. The stratum vasculare is composed of a three-dimensional net of short muscular bundles confined to the uterine corpus (with permission from [21])

attain a more circular arrangement around the intramural part of the tubes. Thus, this part of the tubes is occluded, when the stratum vasculare contracts during parturition or menstruation (Fig. 1a).

Peristaltic and aperistaltic birth

There is only indirect evidence that presumably all Haplorrhini (Anthropoidea) have, like the human, developed a stratum vasculare of the myometrium. This can be derived from studies that were performed by De Snoo in the Javan monkey (*M. fascicularis*) and the domestic pig (*Sus scrofa domesticus*) [27]. On the basis of film recordings during cesarean sections, he could demonstrate fundamental differences of the biomechanical birth processes between the primate and the pig.

In the Ferungulata he described the muscular biomechanics of the uterus during delivery as "peristaltic", while he described those in haplorrhine primates, quite similar to the concentric contractions during delivery in the human, as "aperistaltic". In the Ferungulata, the fetuses are literally pushed outward by peristaltic contraction waves of the myometrium, while in the haplorrhine primates the birth of the fetuses takes place by intermittent-rhythmic increases in intrauterine hydrostatic pressure.

Since Wetzstein [19] had recognized that the stratum vasculare is capable of strong concentric contractions due to its three-dimensional structure of short muscle bundles that simultaneously involve the entire muscle, we conclude that the aperistaltic birth in primates, as described by De Snoo, obviously constitutes the functional consequence of the

Myometrial layers in the human female

Magnetic resonance diffusion tensor imaging

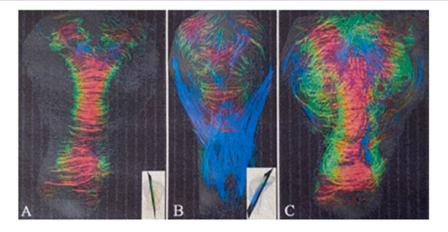

- A. Stratum subvasculare (Archimyometrium; "junctional zone myometrium"
- B. Stratum supravasculare
- C. A plus B and Stratum vasculare

Weiss et al, 2006



specific structure of the stratum vasculare. Thus, the myometrium of subhuman primates appears to be composed, as that of the human female, of an inner circular layer (*stratum subvasculare*; *archimyometrium*; *junctional zone myometrium*), an outer longitudinal layer (*stratum supravasculare*) and a third layer in between, the *stratum vasculare*. Surprisingly, in his studies on the aperistaltic birth process in primates, De Snoo did not mention the stratum vasculare as the morphological basis of this phenomenon. This was probably due to Goerttler's then famous and enforced concept of the structure and functioning of the human myometrium as a double spiral muscular tube [123] that prevailed until it was fully refuted by Wetzstein's studies [19].

As mentioned above, muscular fibers and even muscular bridges in rodents serve to synchronize the peristaltic activity of the circular and longitudinal layers during parturition. It is reasonable to assume that these muscle fibers and muscle bridges between these two layers [105] constitute the *anlage* for the evolutionary development of the stratum vasculare in haplorrhine primates.

Encephalization

The question arises as to why in Haplorrhini, with the stratum vasculare, a third, phylogenetically and ontogenetically young muscle layer [20, 116] developed at all and along with it the 'aperistaltic' birth [27], although in many and also large mammals the synchronized peristaltic muscular power of the circular and longitudinal layer is sufficient for successful completion of a birth. The answer lies in the need for stronger muscular strength in the birthing process in the Haplorrhini, of which the prenatal development is characterized by a preference for brain and therefore head growth

over body growth [124]. This increased encephalization is already present in the haplorrhines after their separation from the strepsirrhines [125].

During the time of the Cretaceous-Terrestrial Revolution (KTR) [126], which ranges from about 120 million years ago to the Cretaceous–Tertiary boundary (K–T boundary) 65 million years ago, previously non-existent habitats had opened up in the course of the continental drift and with the appearance of a new, angiosperm flora, which, as a result of a mosaic of different mutations, led to a splitting of the early Eutheria in the sense of the favored "long fuse model" [127–131]. Thus, probably even before the K–T boundary, the pro-simians (Strepsirrhini) and the Haplorrhini (Anthropoidea) had developed from a common ancestor of the primates [102] (Fig. 3). As a result of their specific locomotion (grasping, climbing and jumping) as well as primarily optical detection of food and, thus, due to the preference for optical over olfactory sensory perception of the environment, the early anthropoids were able to assert themselves as diurnally active animals in the canopies of tropical forests as an arboreal habitat. The preference for optical perception to the detriment of olfactory perception resulted in an increase in the neocortex and, thus, the beginning of an increased brain growth that accelerated in the apes and became explosive only in the last 2-3 million years [97, 124, 132].

Due to a mosaic of parallel, evolutionary processes [24], it was ensured that singleton pregnancy and birth in skull position became the norm. Already, De Snoo points out that all anthropoids take a sitting or squatting position at rest and in sleep [27, 97]. Thus, the head of the fetus can enter into a firm relationship with the pelvis prior to birth [27].

The Tarsier are haplorrhine and considered a sister taxon to the anthropoids [133]. Their eyes are bigger than their whole

Fig. 3 The evolutionary tree of the strepsirrhines and haplorrhine primates is shown. KTR: Cretaceous-Terrestrial Revolution. K-T boundary: time of mass extinction. During the KTR, the haplorrhines developed increased encephalization with predominant optical perception, a stratum vasculare, a uterus simplex, spontaneous ovulation, spontaneous decidualization, singleton pregnancies with delivery in skull presentation, and menstruation in non-conceptive cycles. In this suborder of primates, spontaneous archimetrosis was demonstrated

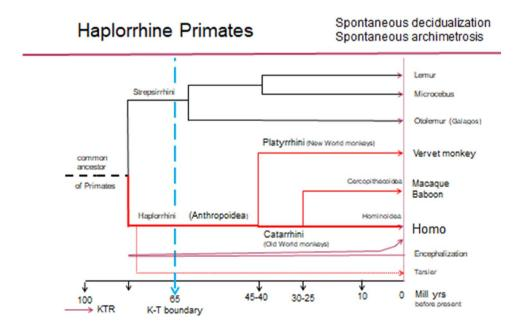



brain. This and some differences in the neural organization of their optical sensory system may be attributed to the fact that they probably secondarily changed from a diurnal to nocturnal activity [134, 135]. They have a uterus simplex and singleton pregnancies. In our context, it is of interest that these animals are forced into a permanent vertical posture, which has to be made possible for them when they are kept in captivity.

The entire female reproductive system of primates, including specific structure and function of the myometrium [19, 27], had principally already reached the stage of development as in humans, when the Cercopithecoidea were separating off the stem line leading to Homo, if not before (Figs. 1, 3). Spontaneous alternating ovulations on the basis of a "permissive" hypothalamic GnRH secretion [136–143], a uterus simplex with a fundo-cornual raphe [14, 116], menstrual bleeding after spontaneous decidualization [23] in all Haplorrhini possibly including the tarsiers and the occurrence of archimetrosis in all Anthropoidea allow the conclusion that the specific development of the reproductive system of haplorrhine primates represents a predisposition to the development of archimetrosis.

In Old World monkeys, birth is often a long-lasting, difficult biomechanical process. With the relatively wide pelvic entrance in the large apes, the birth process seems a bit more effortless [97]. Irrespective of the various theories behind the initiation of the birth process [144–146], after the explosive encephalization in Homo the need for the birth of a largely immature newborn arose. Thus, for the birth and control of the postnatal period, a large concentric contraction force that is provided by the stratum vasculare represented an evolutionary advantage, and it has to be kept in mind that in the wild and also in archaic human societies non-conceptive cycles and menstruation were and still are rather infrequent incidences [7]. However, in the non-conceptual cycle, uterine hypercontractility leads to biomechanical stress and traumatization of deeper layers of the archimetra obviously in all anthropoids (Fig. 4). In some colonies of macaque (Macaca Fuscata), the prevalence of acquiring archimetrosis in captivity with prevention of conception is as high [95] as the prevalence of severe and extreme primary dysmenorrhea in young women [16, 147].

Against this evolutionary background, it will be examined to which extent anamnestic, clinical, histological and immunohistochemical data as well as data obtained by imaging techniques of the extant disease in women are compatible with the concept of auto-traumatization of the uterus exerted by its own biomechanical functions.

Primary dysmenorrhea

Uterine contractions at the end of an ovulatory cycle and labor pains are homologous to each other in their initiation (decline of progesterone blood levels) and functionality (emptying of the uterus). Primary dysmenorrhea reflects increased contractility of the stratum vasculare; it occurs only after ovulatory cycles [148, 149].

Amounting up to 50–60%, the prevalence of primary dysmenorrhea in young women is high [16]. Instead of a pain score, we used in our studies easily remembered anamnestic data to assess the severity of primary dysmenorrhea. We do not consider the more or less mild abdominal pulling that many women experience with the onset of menstruation as dysmenorrhea. Our classification is based on the analgesic requirement [4, 7]:

Mild primary dysmenorrhea: painful contractions that are tolerated without analgesics.

Moderate primary dysmenorrhea: analgesics are occasionally required.

Severe primary dysmenorrhea: persistent perimenstrual need for analgesics.

Extreme dysmenorrhea: absence from school and work (absenteeism).

Particularly women with persistent severe and extreme dysmenorrhea are at high risk of developing archimetrosis. Severe forms of uterine archimetrosis, cystic-cornual angle adenomyosis ("zystische Tubenwinkeladenomyose") [44], also termed salpingitis isthmica nodosa [75], were found only in women with extreme dysmenorrhea [5]. However, even (possibly) asymptomatic women develop archimetrosis over time. Ten years after the last birth, on the occasion of tubal sterilization, approximately 30% of women had peritoneal archimetrosis. The percentage decreased with a decreasing time interval from the last birth [121, 122]. Thus, there appears to be a strength-duration relationship between contraction strength and number of menstrual cycles, which in combination lead to archimetrosis. The circular structure of the muscular fibers of the stratum vasculare just around the intramural part of the tubes [21] may impede and delay the transtubal dissemination of archimetral stem cells into the peritoneal cavity. In any event, almost all women develop perimenopausal adenomyosis (archimetrosis), and 70% of women, who underwent post-mortem examination, had adenomyosis according to classical pathologic-anatomic criteria. Since confirmed peritoneal endometriosis (peritoneal archimetrosis) is often no longer detectable in women in late post-menopause and old age, uterine adenomyosis (uterine archimetrosis) is in the foreground owing to persistent structural changes of the uterus [36, 150].

Uterine contractility

Assuming a mean peristaltic activity of two contraction waves per minute throughout the proliferative phase in stable ovulatory cycles, 5–6 million contraction waves occur during the first 10n years of reproductive maturity, exerting



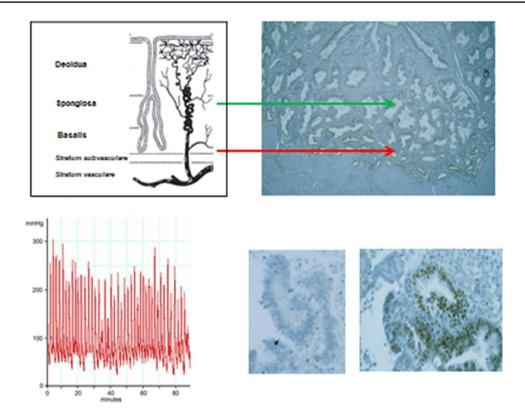

Fig. 4 This is a schematic demonstration of the level of detachment of archimetral tissue in healthy women and in women with uterine hypercontractility and archimetrosis. *Healthy women*: In women with no primary dysmenorrhea or only little discomfort during menstruation, the functionalis is detached on the level of the spongy layer of the endometrium. The decline of progesterone in a non-conceptive cycle results in a progressive shrinkage of the functionalis and a concomittant compression of the spiral arteries. Due to the blood supply of the functionalis by arterioles branching off from the spiral arteries, ischemia occurs only in the functionalis and in the upper spongiosa layers, while the blood supply of the basalis with arterioles branching off from the radial arteries is unaffected. Menstrual blood contains only fragments of menstrual debris with no vital cells. The cells are not vital, because of a longer process of increasing ischemia. The menstrual blood coming from the venous lacunae in the upper

functionalis is dark, watery and not clotting (level of detachment: green arrow). As a physiological process, menstruation in healthy women does not constitute tissue injury. Women with hypercontractility, severe and extreme primary dysmenorrhea: While the shrinkage of the functionalis and the compression of the spiral arteries have already commenced during the late luteal phase with the onset of severe menstrual contractions of the stratum vasculare also the radial arteries and the branching arterioles that supply the basal layer of the endometrium are compressed. This results in acute intermittent ischemia. Fragments of vital basal endometrium with archimetral stem or progenitor cells are detached. Menstrual blood is now mixed with fresh blood coming from the basal arterioles; it becomes more reddish and may coagulate. This is acute injury to the archimetra that induces the process of tissue injury and repair (TIAR) (modified from [15] and [228])

their highest power in the fundal region of the uterine cavity [5]. Similarly, in the first 10n years after the onset of stable cycles, assuming 24–36 neometral contractions per hour, which last for about 36 h with decreasing strength, approximately 110–140 thousand compressions of the archimetra occur during menstruation by the concentric contractions of the stratum vasculare. Due to the distribution of uterine muscle mass, these also develop their strongest force in the fundal region of the uterus [5].

Hyper- and dysperistalsis

In women with endometriosis/adenomyosis (archimetrosis), the mean number of contraction waves is doubled and the intrauterine pressure is increased [1, 8, 83]. This leads to

permanent traumatization at the fundo-cornual raphe of the archimyometrium [2, 14, 116]. In our opinion, this is a predilection site for the development of uterine archimetrosis, since the peristaltic contractions associated with unilateral directed sperm transport can lead to a chronic, cyclically changing, asymmetric mechanical stress and, thus, injury to the stromal fibroblasts at this dividing line of the formerly separated two Müllerian muscle tubes (fundo-cornual raphe) [1–8, 14]. Early focal uterine archimetrosis is often observed with magnetic resonance imaging (MRI) in the midline fundal part of the archimyometrium [9, 10].

Hyperperistalsis probably develops already before menarche when estradiol levels are rising and falling during "occult anovulatory cycles", in which follicles can grow to preovulatory size [151–155]. It may lead to injury and



desquamation of cells and fragments of the basalis and, thus, stem cells because this layer is not yet sheathed by substantial proliferation of the endometrial mucosa.

Compression of the archimetra by the concentric contractions of the stratum vasculare

In our opinion, the essential auto-traumatization occurs due to the increased contractions of the stratum vasculare at the end of an ovulatory cycle, which initially manifest as primary dysmenorrhea [5]. Compression not only of the spiral arteries due to shrinkage of the functionalis, but also of the radial arteries occurs, resulting in intermittent acute ischemia of the basal and subbasal endometrium and its stroma and, in extreme cases, of the entire uterus [147]. Desquamation of deeper layers of the basalis ensues [5, 15]. Now, menstrual bleeding is accompanied by acute injury due to pressure and ischemia (Fig. 4). The blood that is dark, more watery, and non-coagulable during normal menstrual bleeding [156] becomes more reddish and may coagulate in parts since it is mixed with fresh blood from the deeper capillaries that supply the deeper part of the archimetra including the archimyometrium [157–159]. The intrauterine pressure may by far exceed the blood pressure in the arterioles (30 mmHg) during contractions and also between them, so that prolonged uterine ischemia occurs as the pathophysiological basis of extreme primary dysmenorrhea with severe vegetative symptoms and absenteeism [5, 147] (Fig. 4).

From a heuristic and terminological point of view, we do not concur with the notion that 'normal menstrual bleeding', such as described by Ober [156] and the subsequent regeneration of the functionalis, should be considered as a process of "Tissue injury and repair" [160]. As a physiological process, endometrial detachment during normal menstruation only involves the non-vital functional layer of the endometrium (Fig. 4).

There is indirect evidence that the hypercontractility of both, the stratum vasculare and the stratum subvasculare, in women with archimetrosis is associated with an increased oxytocin receptor expression [161–163].

Uterine archimetrosis (adenomyosis)

According to the prevalent definition, uterine archimetrosis (adenomyosis) represents tumors consisting of endometrial glands proliferating into the depth of the uterus and hyperplastic *myometrium* [164, 165]. This definition, however, is inadequate, because it does not refer to the genuine character of hyperplastic archimetral myometrium and, thus, the nature of adenomyosis as an archimetral (Müllerian) organoid tumor with metaplastic (archimetral) muscle tissue [166]. Based on preliminary findings by Sitzenfrey [167],

according to which smaller sub-endometrial lesions were much more frequently encountered in the surgical specimen than large isolated adenomyomas, Frankl [168, 169] coined the term adenomyosis, thus emphasizing the frequently disseminated character of the adenomyotic lesions. Bird and coworkers [164] took up this phenomenon again with the term subbasal adenomyosis.

Furthermore, adenomyosis could only be diagnosed definitively if the glandular proliferations would extend at least one simple field of view deep into the uterus or if the so-called junctional zone (JZ) was at least 12 mm thick on MRI [170, 171]. These criteria may also be based on the view [172] that "endometrium, wherever located, has an inherent proclivity to proliferate into subjacent tissues." Presumably, this view ultimately stems from Recklinghausen's rather casual comment that the chronic reproductive biologic stress on the endometrium, meaning pregnancy and childbirth, could be a stimulus to proliferation [44]. From this, and probably from some of the cases described by Recklinghausen and Cullen, stems the erroneous view that uterine archimetrosis is a disease of the multiparous older woman and has no pathogenetic similarities with peritoneal archimetrosis in the younger woman [173].

There is no doubt that the disease on all levels, such as the uterus, the peritoneal cavity and the periphery of the body, takes time to develop probably dependent upon the severity of and the individual susceptibility to the biomechanical strain. Today, the patients often present with primary sterility, menstrual pain and severe discomfort [15, 62]. Two to four generations ago the patients presented at rather the same age often as parous women and with secondary sterility [45, 49] or the diagnosis was made at tubal sterilization of parous women [121, 122]. This pattern of presentation of symptoms allows the extrapolation of the reproductive potential of women with primary dysmenorrhea back into the early postmenarcheal period of life: they are very fertile. In fact, onset of regular ovulatory menstrual cycles indicates reproductive health (Fig. 5).

Undoubtedly, adenomyosis, like any neoplasm, begins as a very small lesion microscopically [50, 51]. In the now very extensive MRI literature [171, 174–178], focal widths of JZ as small as 6 mm are discussed as indicative of adenomyosis. We used in our studies a width of the JZ of 10 mm and additional visual criteria such as cyst formation to establish the diagnosis of adenomyosis on MRI. The same is true for high-resolution vaginal ultrasonography (VSG) [5, 9, 10, 79].

Hricak [174] could not clearly assign the low-intensity band she first described by MRI in the uterus to any anatomic structure. Tentatively, she used the term "endometrial-myometrial junction." Undoubtedly, the hypointense band-like structure with a mean width of about 5–6 mm in healthy woman [9] represents the stratum subvasculare of



Fig. 5 The age at the birth of the first child in the years 1970 and 2000, respectively, is shown. Data were obtained from the birth book of the Department of Obstetrics and Gynecology of the Klinikum Darmstadt, 63,283 Darmstadt, Germany, Teaching Hospital to the Universities of Frankfurt and Mannheim/Heidelberg. The column (red with green frame) at an age around 14 years is based upon historical data, historical holidays and rites that are connected with sexual maturation and fertility and go in part back into Neolithic times

Age at the birth of the first child

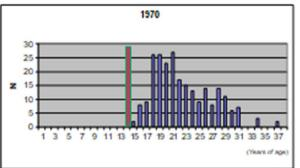



Perimenarcheal marriage and first conception in pre-modern and archaic times

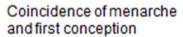

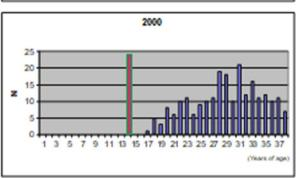

the myometrium that is morphologically characterized by little connective tissue and densely packed cells [179].

The 'expansion' of the JZ should be primarily regarded as a radiological phenomenon. The "broadening" of the JZ [165, 180] actually consists in the destruction of the archimyometrium in the early process [177] and its replacement by newly formed archimetral (Müllerian) muscular tissue. In early cases of development of adenomyosis (uterine archimetrosis) with proliferation of the endometrial glands and basal stroma into the deep layers, at first, a hyperintense disruption of the hypointense structure occurs on MRI. Subsequent stroma-muscular metaplasia then results in a widening of the junctional zone on MRI. This process of the development of uterine archimetrosis may be focally or diffuse [5, 9, 10].

Tissue injury and repair

Hypercontractile leasioning of the archimetra with the desquamation of basal fragments initiates a physiological healing process that, as in other wounds in the body [181–186], involves the local upregulation of P450 aromatase and formation and paracrine action of estradiol as a process of tissue injury and repair (TIAR) [4] and, furthermore, the formation of the "morphogenetic complex" ERB/CXCL12/CXCR4 [6, 160, 187, 188]. Data from animal experiments support this view. In the urodele, it was shown that

experimental heart lesions healed faster when estradiol was injected locally. This effect was mediated by the increased expression of CXCL12 [189].

The CXCR4 receptor on stem cells binds to the chemokine CXCL12, which is upregulated in the endometrium by high estradiol concentrations. There is an accumulation of mesenchymal stem cells in the wound area, which are converted into archimetral progenitor cells in the immediate apical vicinity of the epithelium, as the ligand, CXCL12, is formed in the endometrial epithelium [187, 190]. The attraction of stem cells takes place via the archimetral vascular system [159]. The dividing ESC (ASC) and progenitor cells are HOXA-10 regulated [191] and form endometrial epithelium at the apical parts of the glands through stroma-epithelial transformation and, thus, provide continuity between the original glandular tube and the glands of the newly formed organoid structure. At the opposite pole, through fibromuscular metaplasia, muscular tissue develops. Cullen [49] called these (Müllerian) archimetral structures "uteri en miniature".

The paracrine action of *locally produced* estradiol within the TIAR process, together with ovarian estradiol, may further increase uterine contractility and, thus, the process of injury. It is not clear which factors are responsible in the individual case if and when an adenomyoma becomes arrested in its growth or if it develops in a monstrous uterine tumor of Müllerian tissue. Most likely, the severity and



extent of the trauma is important in this regard as observed in extreme primary dysmenorrhea with the development of cystic cornual angle archimetrosis [5]. In iatrogenic uterine archimetrosis, we observed larger uterine lesions following post-partum curettage and curettages following miscarriages as well as after surgical abortion [75, 78].

The composition of glandular and muscular parts can vary considerably. Secretory and blood drainage from proliferated glandular tubes may be obstructed, resulting in blood-filled cysts that can be detected by hysteroscopy and transvaginal sonography [5, 192–195].

We do not concur with the notion to consider lesions of deeply infiltrating endometriosis (archimetrosis, DIA) that grow into the lower parts of the uterine corpus as a variant of uterine adenomyosis. By definition, they do not fulfill the developmental criteria of uterine adenomyosis (uterine archimetrosis) [196].

Peritoneal and peripheral archimetrosis (endometriosis)

As already suggested by Philipp and Huber [74] and by De Snoo [27], the cells that cause peritoneal archimetrosis must come from a deeper layer of the endometrium and must have the potential of stem cells (genitoblasts). This has been experimentally substantiated by demonstrating that in patients suffering from peritoneal archimetrosis, basal endometrial fragments were detached during menstruation in a significantly higher proportion than in controls without the disease. From these data, it was concluded that in women with peritoneal archimetrosis basal endometrial fragments with stem cell character were shed via the tubes into the peritoneal cavity, where they implant and proliferate to archimetrotic lesions [15]. In such studies, it is often difficult but of paramount importance to recruit adequate young healthy controls with regular cycles, proven fertility, absence of primary dysmenorrhea and that of uterine archimetrosis as demonstrated by a normal stratum subvasculare (archimyometrium, "junctional zone myometrium") by MRI or transvaginal sonography [197]. Infertility is often associated with focal adenomyosis [198].

Transplantation of the endometrium of mice into their peritoneal space initially leads to a seemingly complete destruction of the transplanted tissue with loss of the glandular structures within a few days. Only some days thereafter, apparently from surviving progenitor cells and along with the formation of vessels, a new archimetral structure with typical formation of glands develops at the site of the implantation [199].

In animal experiments, human transplanted archimetral stem cells (ASC) or progenitor cells regulated like the native tissue by HOXA-10 [191] form endometrial glandular

epithelium by stromal—epithelial transformation and muscular tissue by fibromuscular metaplasia [28]. It is likely that after vascular or transtubar dissemination of the cells from the uterus as well as after their implantation in the periphery of the body or in the peritoneal cavity, the same processes of differentiation take place [29]. Accordingly, with the archimetrotic lesions Müllerian organoid structures develop that in principle have the same tissue composition as the primordial uterus or the later archimetra [15] (Fig. 1e, f).

Bird and coworkers [164] described in their study on patients undergoing hysterectomy that the most frequent menstrual disorders were not encountered in patients with extensive adenomyosis, but rather in women with subbasal lesions. Premenstrual and postmenstrual spotting is considered as a typical symptom of endometriosis [45]. Therefore, we consider that the seeding of vital endometrial fragments containing stem or progenitor cells may already or even preferentially occur in the early phase of the development of uterine archimetrotic lesions. It also has to be taken into consideration that due to increased intrauterine pressure and cervico-fundal peristaltic activity, which is already present at the end or immediately after the menstruation in women with peritoneal archimetrosis [1, 81, 82], proliferating progenitor cells of the early functionalis [200] are transported via the tubes into the peritoneal cavity.

The stratum vasculare as well as the stratum subvasculare (archimyometrium) are in the case of hypercontractility both involved in the transtubal dissemination of archimetral stem or progenitor cells.

The increased neometral contractions repeatedly lead to deep injuries of the endometrium with detachment of fragments of vital basalis, which contain archimetral bone marrow-derived stem cells due to the chronic process of wound healing (TIAR) and also resident progenitor cells and may be disseminated into the periphery of the body or by retrograde blood flow into the peritoneal cavity.

In addition, the increased peristalsis of the archimyometrium (hyperperistalsis) results in a permanent "Durchwalkung" (kneading) of the injured endometrium in cervico-fundal direction. This effect is enhanced when hyperperistalsis changes at mid-cycle and high estradiol levels into dysperistalsis with convulsive contractions of the entire uterus [1]. This constant kneading of the injured uterus through hyper- and dysperistalsis may contribute together with the hypercontractility of the stratum vasculare to the lymphatic dissemination of stem and progenitor cells into the periphery of the body. Accordingly, endometrial tissue has been detected in pelvic lymph nodes and the groin in patients with endometriosis [201, 202].



Persistence of archimetrosis by biomechanical strain

Predilection sites of extra-uterine archimetrosis

After Cullen's detailed description of the localization of extra-uterine archimetral foci [51], other sites of predilection, such as the retrocoecale area and the peritoneum of the diaphragm, have been further recognized. Dramatic catamenial conditions, such as recurrent pneumothorax or seizures, have shown that the pleura and brain, among others, may be involved [203–206].

The topography of the uterus, tubes, ovaries, and the other intraperitoneal and extra-peritoneal abdominal organs such as the intestine and urinary bladder is certainly of importance, in that increased menstrual detritus may collect in the dependent areas of the abdomen and in the various niches formed by different organs. However, the crucial criterion in both intraperitoneal and peripheral archimetrosis is not the implantation of endometrial epithelium and stroma as such, but the onset and persistence of the proliferative and inflammatory processes by stem and progenitor cells as a result of local trauma.

Thus, the question arises whether predilection sites of extra-uterine archimetrosis in the body are characterized by persistent biomechanical strain. This view appears to be supported by the localization of the lesions, as described by Cullen [51], and continues to be supported by newly described sites such as the pleura and the diaphragm [203, 204]. Deep infiltrating archimetrosis should therefore serve to enforce our view that the persistence and possibly progression of extra-uterine archimetrosis at whatever site in the body is supported by constant biomechanical strain.

Deeply infiltrating archimetrosis (DIA)

Deeply infiltrating archimetrosis (DIA) is the most painful and debilitating variant of the disease and has been the subject of extensive discussion for decades regarding its development [207–209]. According to a proposed definition, deeply infiltrating archimetrosis (endometriosis) is present when the depth of infiltration of the foci exceeds 5 mm [65, 210]. Such foci preferentially start in the pouch of Douglas. From there, they may extend into the sacrouterine ligaments, caudally into the cervix and the vagina, may penetrate into the rectum and obstruct the ureters. DIA may also penetrate into the lower parts of the uterine corpus and falsely considered as a special variant of uterine archimetrosis [196]. DIA is the subject of a special classification system, the Enzian classification [211–213].

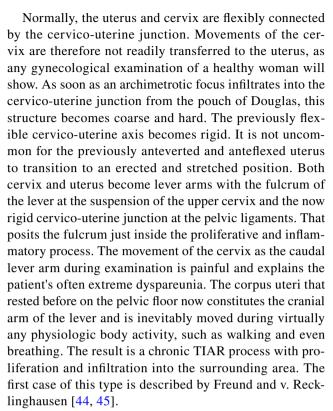

On the basis of these considerations the following general view of the pathophysiology of peritoneal archimetrosis is proposed.

Following a TIAR process on the level of the basal endometrium, archimetral stem cells (ASC) or progenitor cells are transported to the extra-uterine foci and form archimetral organoid structures following the HOXA-10 program ("micro-primordial uteri") [15]. Like uterine archimetrosis, the peritoneal variety follows vascular structures, since only through them the attraction of stem cells occurs. Formation of capillaries [199] as well as sprouting of nerve fibers in and around the focus is massively promoted by estradiol-dependent growth factors, such as vascular endothelial growth factor (VEGF) and nerve growth factor (NGF) [32]. At sites without mechanical stress and therefore without the paracrine morphogenetic effect of estradiol, implanted endometrial tissue spontaneously regresses forming white fibrotic scars.

In the persistent archimetrotic foci, peripheral estradiol levels and paracrine estradiol concentrations appear to act additively. Reduction of either component (suppression of ovarian function or, for example, resolution of an adhesion between the intestine and uterus to terminate the local biomechanical irritation and TIAR process) may terminate the local proliferative and inflammatory process. Occasionally, with the administration of aromatase inhibitors [214], additional direct drug intervention in the TIAR process may be necessary to deprive the basal morphogenetic



complex consisting of ER-beta, CXCL12, and CXCR4 of estrogenic supply.

Cross talk between Müllerian organoid structures

Subfertility and infertility in the presence of minimal and mild peritoneal archimetrosis with patent tubes and unaffected tubo-ovarian complex has been considered as idiopathic, because operative or hormonal treatment did not result in a significant improvement of fertility [215, 216]. At the time of these studies, however, uterine archimetrosis had not at all been taken into consideration. Thus, in any event, removal of peritoneal lesions was widely not considered a successful option for improving fertility in patients suffering from peritoneal archimetrosis. Rickes and coworkers [217] for the first time demonstrated that in patients with severe peritoneal archimetrosis the pregnancy rate was significantly improved, if prior to in vitro fertilization (IVF) a systemic treatment with a long-acting gonadotropin-releasing hormone (GnRH) analog was performed. This positive effect on the pregnancy rate could not be demonstrated in patients suffering from minimal to mild peritoneal archimetrosis. Again, at that time uterine archimetrosis was not taken into consideration.

Surprisingly, radical surgery of peritoneal archimetrosis resulted in an improved pregnancy rate in spontaneous and IVF cycles in comparison to untreated patients. Furthermore, it could be demonstrated that "inflammatory" markers that could be detected in the peritoneal archimetrotic lesions as well as in the endometrium of the affected women had disappeared in the endometrium after the eradication of the peritoneal lesion. Unfortunately, whether at all and to what extent uterine archimetrosis was present in these patients was not documented by vaginal ultrasound or MRI in this study. On the basis of our own results, we assume that these patients had both, uterine and peritoneal archimetrosis [61, 218–220]

We would like to denominate this phenomenon as "Müllerian" crosstalk. A crosstalk between the peritoneal archimetrotic lesions and the endometrium has been repeatedly described in studies performed in subhuman primates [221, 222]. Sufficient explanations of this phenomenon are still lacking. Our concept that archimetrotic lesions are to be considered as archimetral ("Müllerian") organoid structures could provide an approach toward an explanation. As outlined before, florid archimetrotic lesions, such as DIA, are subjected to chronic biomechanical stress. In consequence of this ongoing tissue injury and repair process (TIAR), bone-marrow derived stem cells are mobilized and arrested presumably not only in the active lesion but also at other archimetrotic or archimetral sites with the presence of CXCL12 as the ligand to the receptor CXCR4 [160], such as in the uterus, where they are converted into

archimetral progenitor cells and enter a proliferative process. A direct cross talk via the circulation between archimetral and archimetrotic tissue involving cellular elements, specific macrophages and chemokines and not necessarily involving the bone marrow loop could also be possible [68, 223].

This ongoing cross talk could be the pathophysiological basis for the notion that women with severe archimetrosis are suffering from a generalized inflammatory status and that archimetrosis could be considered a systemic disease [62, 68, 224–226].

Conclusions

Based on evolutionary, clinical and experimental evidence, the concept of tissue injury and repair (TIAR) is the most parsimonious explanation for the development of archimetrosis that is initiated at the level of the basal endometrium and induced by uterine hypercontractility in non-conceptual cycles. With the beginning of encephalization during the Cretaceous—Terrestrial revolution and with the parallel evolution of a third myometrial layer, the stratum vasculare, the process of birth had dramatically changed and gave rise to a new mammalian order, the haplorrhine primates, with an inherent predisposition to develop archimetrosis.

The main clinical finding is to be able to define a special risk population due to the high prevalence of primary dysmenorrhea today. Although 60–80% of all women develop premenopausal archimetrosis (adenomyosis/endometriosis), about 10–15% of them are affected at a younger age. Presumably, there is a pathophysiologic continuum in the strength of uterine contractility based on the expression of oxytocin receptors with an evolutionary selection in favor of hypercontractility going back well into the development of menstruating primates.

Pathogenesis develops in three intertwined processes

- The traumatization of the archimetra in the area of endometrial-myometrial junction by organ-specific biomechanical functions.
- The activation of the non-organ-specific, but physiological TIAR process for local production of estradiol and formation of the also non-organ-specific basal morphogenetic complex for attraction of mesenchymal stem cells (MSCs) to the site of trauma.
- 3. Organ-specific differentiation of MSC into endometrial (ESC) or archimetral stem cells (ASC) and their proliferation and further differentiation into all tissue components of the archimetra such as endometrial epithelium, stroma and metaplastic muscle fibers. Archimetrotic lesions are considered as archimetral ("Müllerian")



organoid structures. In principle, iatrogenic archimetrosis develops in the same way.

Focal and diffuse proliferations of Müllerian tissue destroy the functional morphology of the "junctional zone myometrium" (archimyometrium). In MRI and TVS, these proliferations are seen as "widening" of the junctional zone or "halo" and serve as diagnostic criteria.

There is a high association of uterine archimetrosis with peritoneal archimetrosis. Fragments of basal endometrium containing stem or progenitor cells are disseminated into the peritoneal cavity via the tubes and into the body periphery via the vascular system, forming foci of archimetrosis. They are composed of all archimetral elements ("mini primordial uteri") and persist at sites of chronic mechanical stress.

Early menarche with early onset of regular ovulatory cycles and particularly high contractile activity of the stratum vasculare of the uterus as indicated by primary dysmenorrhea are characteristic for women with a high although, without doubt, individually varying risk for developing archimetrosis. But at the same time, these criteria indicated reproductive health for thousands of years. This is, in our opinion, an important conjecture resulting from our pathogenetic and pathophysiological concept and a translational aspect of our research, in that suppressing hypercontractility as early as possible after onset of menarche and primary dysmenorrhea, a the disease and its sequels could be prevented and health and fertility may be preserved.

Author contributions All authors contributed equally to the writing of the manuscript.

Funding No funds, grants or other support was received.

Declarations

Conflict of interest All authors declare that they have no conflicts of interests.

Open Access This article is licensed under a Creative Commons Attribution 4.0 International License, which permits use, sharing, adaptation, distribution and reproduction in any medium or format, as long as you give appropriate credit to the original author(s) and the source, provide a link to the Creative Commons licence, and indicate if changes were made. The images or other third party material in this article are included in the article's Creative Commons licence, unless indicated otherwise in a credit line to the material. If material is not included in the article's Creative Commons licence and your intended use is not permitted by statutory regulation or exceeds the permitted use, you will need to obtain permission directly from the copyright holder. To view a copy of this licence, visit http://creativecommons.org/licenses/by/4.0/.

References

- Leyendecker G, Kunz G, Wildt L, Beil D, Deininger H (1996) Uterine hyperperistalsis and dysperistalsis as dysfunctions of the mechanism of rapid sperm transport in patients with endometriosis and infertility. Hum Reprod 11:1542–1551
- Leyendecker G, Kunz G, Noe M, Herbertz M, Mall G (1998) Endometriosis: a dysfunction and disease of the archimetra. Hum Reprod Update 4:752–762
- Wildt L, Kissler S, Licht P, Becker W (1998) Sperm transport in the human female genital tract and its modulation by oxytocin ass assessed by hysterosalpingography, hysterotonography, electrohysterography and Doppler sonography. Hum Reprod Update 4:655–666
- Leyendecker G, Wildt L, Mall G (2009) The pathophysiology of endometriosis and adenomyosis: tissue injury and repair. Arch Gynecol Obstet 280:529–538
- Leyendecker G, Bilgicyildirim A, Inacker M, Stalf T, Huppert P, Mall G, Böttcher B, Wildt L (2015) Adenomyosis and endometriosis. Re-visiting their association and further insights into the mechanisms of auto-traumatisation. An MRI study. Arch Gynecol Obstet 291:917–932
- Leyendecker (2019a) Pathogenese und Pathophysiologie der Adenomyose und Endometriose (Archimetrose). In: Ebert AD (Hrsg) Endometriose. Ein Wegweiser für die Praxis, 5. Aufl. De Gruyter, Berlin
- Leyendecker G, Wildt L (1919) Evolutionäre Aspekte in der Pathogenese und Pathophysiologie von Adenomyose und Endometriose. J Gynäkol Endokrinol 29:110–121
- Kunz G, Beil D, Deininger H, Wildt L, Leyendecker G (1996)
 The dynamics of rapid sperm transport through the female genital tract. Evidence from vaginal sonography of uterine peristalsis (VSUP) and hysterosalpingoscintigraphy (HSSG). Hum Reprod 11:627–632
- Kunz G, Beil D, Huppert P, Leyendecker G (2000) Structural abnormalities of the uterine wall in women with endometriosis and infertility visualized by vaginal sonography and magnetic resonance imaging. Hum Reprod 15:76–82
- Kunz G, Beil D, Huppert P, Noe M, Kissler S, Leyendecker G (2005) Adenomyosis in endometriosis—prevalence and impact on fertility. Evidence from magnetic resonance imaging. Hum Reprod 20:2309–2316
- Leyendecker G, Kunz G, Kissler S, Wildt L (2006) Adenomyosis and reproduction. Best Pract Res Clin Obstet Gynaecol 20:523–546
- Leyendecker G, Wildt L (2011) A new concept of endometriosis and adenomyosis: tissue injury and repair (TIAR). Hum Mol Biol Clin Investig 5:125–142
- 13. Leyendecker G, Kunz G, Noe M, Herbertz M, Beil, D, Huppert P, Mall G (1999) Die Archimetra als neues morphologisch-funktionelles Konzept des Uterus sowie als Ort der Primärerkrankung bei Endometriose Reproduktionsmedizin 15: 356–371
- Leyendecker G (2000) Endometriosis is an entity with extreme pleiomorphism. Hum Reprod 15:4–7
- Leyendecker G, Herbertz M, Kunz G, Mall G (2002) Endometriosis results from the dislocation of basal endometrium. Hum Reprod 17:2725–2736
- Burnett MA, Antao V, Black A, Feldman K, Grenville A, Lea R, Lefebvre G, Pinsonneault O, Robert M (2005) Prevalence of primary dysmenorrhea in Canada. J Obstet Gynaecol Can 27(8):765–770
- 17. Daum W (1985) Ursemitische religion. Kohlhammer, Stuttgart
- 18. Potts M, Short R (1999) Ever since Adam and Eve: the evolution of human sexuality. Cambridge University Press, Cambridge



- Wetzstein R (1965) Der Uterusmuskel Morphologie. Arch Gynecol 202:1–13
- Noe M, Kunz G, Herbertz M, Mall G, Leyendecker G (1999) The cyclic pattern of the immunocytochemical expression of estrogen and progesterone receptors in human myometrial and endometrial layers: characterization of the endometrial-subendometrial unit. Hum Reprod 14:101–110
- Weiss S, Jaermann T, Schmid P, Staempfli P, Boesiger P, Niederer P, Caduff R, Bajka M (2006) Three dimensional fiber architecture of the nonpregnant human uterus determined ex vivo using magnetic resonance diffusion tensor imaging. Anat Rec A Discov Mol Cell Evol Biol 288:84–90
- Strassmann BI (1996) The evolution of endometrial cycles and menstruation. Q R Biol 71:181–220
- Emera D, Romero R, Wagner G (2012) The evolution of menstruation: a new model for genetic assimilation. Bioassays 34:26–35
- Williams BA, Kay RF, Kirk EC (2010) New perspectives on anthropoids origins. PNAS 107:4797–4804
- Mossman HW (1989) Comparative anatomy. In: Wynn RM, Jolly WP (eds) Biology of the uterus, 2nd edn. Plenum, New York, pp 19–34
- Spooner MK, Lenis YY, Watson R, Jaimes D, Patterson AL (2021) The role of stem cells in uterine involution. Reproduction 161:R61–R77
- De Snoo K (1942) Das Problem der Menschwerdung im Lichte der vergleichenden Geburtshilfe. Verlag von Gustav Fischer, Jena
- Gargett CE, Schwab KE, Deane JA (2016) Endometrial stem/progenitor cells: the first 10 years. Hum Reprod Update 22:137–163
- Cousins FL, Dorien OF, Gargett CE (2018) Endometrial stem/ progenitor cells and their role in the pathogenesis of endometriosis. Best Pract Clin Res Obstet Gynecol 50:27–38
- Sampson JA (1927) Peritoneal endometriosis due to the menstrual dissemination of endometrial tissue into the peritoneal cavity. Am J Obstet Gynecol 14:422–429
- Anaf V, Simon P, Fayt I, Noel JC (2000) Smooth muscles are frequent components of endometriotic lesions. Hum Reprod 15:767–771
- Anaf V, Simon P, El Nakadi I, Fayt I, Simonart T, Buxant F, Noel JC (2002) Hyperalgesia, nerve infiltration and nerve growth factor expression in deep adenomyotic nodules, peritoneal and ovarian endometriosis. Hum Reprod 17(7):1895–1900
- Barcena de Arellano ML, Gericke J, Reichelt U, Ebert AD, Chiantera V, Schneider A, Mechsner S (2011) Immunohistochemical characterization of endometriosis-associated smooth muscle cells in human peritoneal endometriotic lesions. Hum Reprod 26:2721–2730
- Gellersen B, Brosens JJ (2014) Cyclic decidualization of the human endometrium in reproductive health and failure. Endocr Rev 35:851–905
- von Rokitansky K (1960) Über Uterusdrüsen-Neubildung in Uterus- und Ovarial-Sarkomen. Z Gesellschaft Ärzte 16:577–581
- Emge LA (1962) The elusive adenomyosis of the uterus. It's historical past and it's present state of recognition. Am J Obstet Gynecol 83:1541–1563
- Hudelist G, Keckstein J, Wright JT (2008) The migrating adenomyoma: past views on the etiology of adenomyosis and endometriosis. Fertil Steril 92:1536–1543
- 38. Batt RE (2011) A history of endometriosis. Springer, New York
- Benagiano G, Brosens I (2006) History of adenomyosis. Best Pract Res Clin Obstet Gynaecol 20:449–463
- Benagiano G, Brosens I (2011) Who identified endometriosis. Fertil Steril 95:13–16
- 41. Martin DC (2020) Endometriosis concepts and theories revised 2/23/20. http://www.danmartinmd.com/files/endotheory.pdf. Accessed 8 Dec 2020

- Virchow R (1858) Cellularpathologie in ihrer Begründung auf physiologische und pathologische Gewebelehre. Verlag von August Hirschwald, Berlin
- Recklinghausen F. Vortrag vor dem Medicinisch-naturwissenschaftlichen Verein. Straßburg, 19. Mai1893
- von Recklinghausen F (1896) Die Adenomyomata und Cystadenomyomata des Uterus und der Tubenwandung: ihre Abkunft von Resten des Wolff'schen Körpers. August Hirschwald Verlag, Berlin
- 45. Freund WA (1896) Klinische Notizen zu den voluminösen Adenomyomen des Uterus. In: Recklinghausen von F (ed) Die Adenomyomata und Cystadenomyomata des Uterus und der Tubenwandung: ihre Abkunft von Resten des Wolff'schen Körpers. August Hirschwald Verlag, Berlin
- Freund AW (1877) Eine neue Methode der Exstirpation des ganzen Uterus. Breitkopf und Härtel, Leipzig 1877 (Sammlung klinischer Vorträge. Gynäkologie. 41)
- 47. Cullen TS (1896) Adenomyoma uteri diffusum benignum. Johns Hopkins Hosp Rep 6:133–157
- 48. Kossmann R (1897) Die Abstammung der Drüsenschläuche in dem Uterus und in den Tuben. Arch Gynec 54:359–381
- Cullen TS (1903) Adeno-Myome des Uterus. (Festschrift Johannes Orth) Verlag von August Hirschwald, Berlin
- Cullen TS (1908) Adenomyoma of the uterus. W.B. Saunders Company, Philadelphia
- 51. Cullen TS (1920) The distribution of adenomyoma containing uterine mucosa. Arch Surg 1:215–283
- Albrecht H (1955) Die Endometriose. In: Seitz L, Amreich AI (eds) Biologie und Pathologie des Weibes, Ban4, Gynäkologie I, pp 190–288
- American Fertility Society (1985) Revised American Fertility Society classification of endometriosis. Fertil Steril 43:351–352
- American Society for Reproductive Medicine (1996) Revised American Society for Reproductive Medicine classification of endometriosis: 1996. Fertil Steril 67:817–821
- 55. Bulun SE (2009) Endometriosis. N Engl J Med 360(3):268–279
- Aghajanova L, Hamilton A, Kwintkiewicz J, Vo KC, Giudice LC (2009) Steroidogenic enzyme and key decidualization marker dysregulation in endometrial stromal cells from women with versus without endometriosis. Biol Reprod 80(1):105–114 (Epub 2008 Sep 24)
- Liu H, Lang JH (2011) Is abnormal eutopic endometrium the cause of endometriosis? The role of eutopic endometrium in pathogenesis of endometriosis. Med Sci Monit 17(4):RA92–RA99
- Burney RO, Giudice L (2012) Pathogenesis and pathophysiology of endometriosis. Fertil Steril 98(3):511–519
- 59. Rogers PAW, Adamson GD, Al-Jefout M, Becker CM, D'Hooghe TM, Dunselman GAJ, Fazleabas A, Giudice LC, Horne AW, Hull ML, Hummelshoij L, Missmer SA, Montgomery GW, Stratton P, Taylor RN, Rombauts L, Saunder PT, Vincent K, Zondervan K, WES/WERF Consortium for Research Priorities in Endometriosis (2017) Research priorities for endometriosis: recommendations from a global consortium of investigators in endometriosis. Reprod Sci 24(2):202–226
- 60. Johnson NP, Hummelshoij L, Adamson GD, Keckstein J, Taylor HS, Abrao MS, Bush D, Kiesel L, Tamini R, Sharpe-Timms KL, Rombauts L, Giudice LC, World Endometriosis Society Sao Paulo Consortium (2017) World Endometriosis Society consensus on the classification of endometriosis. Hum Reprod 32:315–324
- Lessey BA, Kim JJ (2017) Endometrial receptivity in the eutopic endometrium of women with endometriosis: it is affected, and let me show why. Fertil Steril 108:19–27



- Bulun SESE (2019) Endometriosis. In: Strauss JF III, Barbieri RL (eds) Yen & Jaffe's reproductive endocrinology. Elsevier, Amsterdam
- Lagana AS, Garzon S, Götte M, Vigano P, Franch M, Ghezzi F, Martin DC (2019) The pathogenesis of endometriosis: molecular and cell biology insights. Int J Mol Sci 20(22):5615
- Zondervan KT, Becker C, Missmer SA (2020) Endometriosis. N Engl J Med 382:1244–1256
- Koninckx PR, Ussia A, Adamyan L, Wattiez A, Gomel V, Martin DC (2019) Pathogenesis of endometriosis: the genetic/epigenetic theory. Fertil Steril 111:327–339
- Filby CE, Rombauts L, Montgomery GW, Giudice LC, Gargett CE (2020) Cellular origins of endometriosis: towards novel diagnostics and therapeutics. Sem Reprod Med 38:1–15
- Dinsdale N, Nepomnaschy CB (2021) The evolutionary biology of endometriosis. Evol Med Pub Health 9:174–191
- Taylor HS, Kotlyar AM, Flores VA (2021) Endometriosis is a chronic systemic disease: clinical challenges and novel innovations. Lance 397:839–852
- Garcia-Segura LM, Wozniak A, Azcoitia I, Rodriguez JR, Hutchison RE, Hutchison JB (1999) Aromatase expression by astrocytes after brain injury: implications for local estrogen formation in brain repair. Neuroscience 89(2):567–578
- Garcia-Segura LM (2008) Aromatase in the brain: not just for reproduction anymore. J Neuroendocrinol 20:705–712
- Blumenkrantz MJ, Gallagher N, Bashore RA, Tenckhoh H (1981) Retrograde menstruation in women undergoing chronic peritoneal dialysis. Obstet Gynecol 57:667–672
- Halme J, Hammond MG, Hulka JF, Raj SG, Talbert LM (1984) Retrograde menstruation in healthy women and in patients with endometriosis. Obstet Gynecol 64:151–154
- Heim K (1927) Beitrag zur Frage der Verschleppungsmöglichkeit und Wachstumsfähigkrit menschlicher Uterusschleimhaut Zbl. Gynäk 51:1818–1821
- Philipp E, Huber H (1939) Die Entstehung der Endometriose, gleichzeitig ein Beitrag zur Pathologie des interstitiellen Tuben Abschnittes Zbl Gyn 63:7–40
- Meyer R (1930) Adenomyosis, adenofibrosis und adenomyom.
 In: Stoeckel W (ed) Handbuch der Gynäkologie. Sechster Band/ Erste Hälfte. J.F. Bergmann, München, pp 356–669
- Counseller VS (1938) Endometriosis. A clinical and surgical review. Am J Obstet Gynecol 36:877–886
- Novak E, Alves de Lima O (1948) A correlative study of adenomyosis and pelvic endometriosis, with special reference to the hormone reaction of ectopic endometrium. Am J Obstet Gynecol 56:634–644
- 78. Kindermnn G (1988) Endometriose: Wesen und Entstehung. In: Käser O, Friedberg V, Ober KG, Thomsen K, Zander J (eds) Gynäkologie und Geburtshilfe Band III Teil, vol 2, pp 13.1–13.27
- Exacoustos C, Luciano D, Corbett B, De Felice G, Di Feliciantonio M, Luciano A, Zupi E (2013) The uterine junctional zone:
 a 3 dimensional ultrasound study of patients with endometriosis.
 Am J Obstet Gynecol 209:248.e1–7
- Maruyama S, Imanaka S, Nagayasu M, Kimura M, Kobayashi H (2020) Relationship between adenomyosis and endometriosis; different phenotypes of a single disease? Eur J Obstet Gynecol Reprod Biol 253:191–197
- Mäkäräinen L (1988) Uterine contractions in endometriosis: effects of operative and danazol treatment. J Obstet Gynecol 9:134–138
- Salamanca A, Beltran E (1995) Subendometrial contractility in menstrual phase visualised by transvaginal sonography in patients with endometriosis. Fertil Steril 64:193–195
- Bulletti C, De Ziegler D, Polli V, Del Ferro E, Palini S, Flamigni
 C (2002) Characteristics of uterine contractility during menses

- in women with mild to moderate endometriosis. Fertil Steril 77:156–1161
- MacKanzie WF (1975) Animal model: endometriosis in rhesus monkeys. Am J Path 80:341–344
- Bertens APMG, Helmond FA, Hein PR (1982) Endometriosis in the rhesus monkey. Lab Anim 16:281–284
- Barrier BF, Malinowski MJ, Dick EJ, Hubbard GB, Bates GW (2003) Adenomyosis in the baboon is associated with primary infertility. Fertil Steril 82(Suppl. 3):1091–1094
- 87. Barrier BF, Allison J, Hubbard GB, Dick EJ, Brasky KM, Schust DJ (2007) Spontaneous adenomyosis in the chimpanzee (*Pan troglodytes*): a first report and review of the literature: case report. Hum Reprod 22:1714–1717
- 88. Dore M, Lagace A (1985) Spontaneous external Endometriosis in a gorilla (*Gorilla gorilla*). Can Vet J 26:347–349
- Graham KJ, Hulst FA, Vogelnest L, Fraser IS, Shilton CM (2009) Uterine adenomyosis in an orangutan (*Pongo abelii pygmaeus*). Austr Vet J. https://doi.org/10.1111/j.1751-0813.2008.00370.x
- D'Hooghe TM, Bambra CS, Cornillie FJ, Isahakia M, Konincks PR (1991) Prevalence and laparoscopic appearance in spontaneous endometriosis in the baboon (*Papio anubis, Papio cyno*cephalus). Biol Reprod 45:411–416
- 91. Gruber-Dujardin E, Bleyer M, Mätz-Rensing K (2017) Morphological and immunohistochemical characterization of spontaneous endometriosis in rhesus macaques (*Macaca mulatta*). Primate Biol 4:77–91
- 92. Kondova I, Braskamp G, Heidt PJ, Collignon W, Haaksma T, de Groot N, Otting N, Dixidis G, Westmoreland SV, Vallender EJ, Bontrop RE (2017) Spontaneous endometriosis in rhesus macaques: evidence for a genetic association with specific MAMU-AIalleles. Primate Biol 4:117–125
- 93. Hayashi K, Nakayama M, Iwatani C et al (2020) The natural history of spontaneously occurred endometriosis in cynomolgus monkeys by monthly follow-up laparoscopy for two years. Tohoku J Exp Med 251(4):241–253
- Okeson DM, Higbie CT, Mylniczenko ND, Haynes A, Bennett S, Klocke E, Carpenter JW (2016) Management of endometriosis in two captive mandrills (Mandrillus Sphinx). J Zoo Wildl Med 47:614–617
- Gall AJ, Olds JE, Wünschmann A, Selmic LE, Rasmussen J, Lewis AD (2018) Lesions of the female reproductive tract in Japanese Macaque (*Macaca Fuscata*) of two captive colonies. J Zoo Wildl Med 49:79–85
- Fleagle JG (2013) Primate adaptation and evolution. Academic Press, London
- Encyclopaedia Britannica. Primate (2021) Encyclopaedia Britannica, Inc
- Rasweiler JJ (1991) Spontaneous decidual reactions and menstruation in the black mastiff. Molussus Ater A J Anat 191:1–22
- Rasweiler JJ (1999) The black mastiff bat (Molussus Ater): a novel mammalian model for studies of ovarian, uterine, and placental biology. J Exp Zool Suppl 4:210–212. https://doi.org/10. 1002/jez.1402560446
- Bellafiore N, Cousins F, Temple-Smith P, Dickinson H, Evans J (2018) A missing piece: the spiny mouse and the puzzle of menstruating species. J Mol Endocrinol 61:R25–R41
- Catalini L, Fedder J (2020) Characteristics of the endometrium in menstruating species: lessons from the animal kingdom. Biol Reprod 102:1160–1169
- Martin RD (2007) The evolution of human reproduction: a primatological perspective. Am J Phys Anthropol 50(Suppl 45):59–84
- Kunz G, Kissler S, Wildt L, Leyendecker G (2000) Uterine peristalsis: directed sperm transport and fundal implantation of the blastocyst. In: Fillicori M (ed) Endocrine basis of reproductive function. Monduzzi, pp 409–422



- Tomiyasu BA, Chen CJ, Marshall JM (1988) Comparison of the activity of circular and longitudinal myometrium from pregnant rats; co-ordination between muscle layers. Clin Exp Pharmacol Physiol 15(9):647–656
- 105. Kagami K, Ono M, Lizuka T, Matsumoto T, Hosono T, Sekizuka-Kagami N, Shinmyo Y, Kawasaki H, Fujiwara H (2020) The longitudinal and circular muscle fibers—a potential stratum to coordinate uterine contractions. Sci Rep. https://doi.org/10. 12038/s41598-.020-65299-0
- Elliot MG, Crespi BJ (2009) Phylogenetic evidence for early hemochorial placentation in eutherian. Placenta 30:949–967
- Martin JF, Wagner GP (2019) The origin of platelets enabled the evolution of eutherian placentation. Biol Lett 15:20190374. https://doi.org/10.1098/rsbl.2019.037
- 108. Zhang X, Zhu C, Lin H, Yang Q, Ou Q, Li Y, Che Z, Racey P, Zhang S, Wang H (2007) Wild fulvus fruit bats (*Rousettus leschenaulti*) exhibit human-like menstrual cycle. Biol Reprod 77:358–364
- Wimsatt WA (1979) Reproductive asymmetry and unilateral pregnancy in chiroptera. J Reprod Fertil 56:345–357
- Lagana AS, Garzon S, Franchi M, Casarin J, Gullo G, Ghezzi F
 (2018) Translational animal models for endometriosis research:
 a long and windy road. Ann Transl Med 6(22):431
- Story L, Kennedy S (2004) Animal studies in endometriosis: a review. ILAR 45:132–138
- Braundmeier AG, Fazleabas AT (2009) The non-human primate model of endometriosis: research and implications for fecundity. Mol Hum Reprod 15:577–586
- Yamanaka A, Kimura F, Takebayashi A, Kita N, Takahashi K, Murakami T (2012) Primate model research for endometriosis. Tohoku J Exp Med 226:95–99
- Brenner RM, Slayden Ov D (2012) Molecular and functional aspects of menstruation in the macaque. Rev Endocr Metab Disord 13:309–318
- 115. Nishimoto-Kakiuch A, Netsu S, Okabayashi S, Tanigushi K, Tanimura H, Kat A, Sankai M, Konno R (2018) Spontaneous endometriosis in cynomolgus monkeys as a clinically relevant experimental model. Hum Reprod 33:1228–1236
- Werth R, Grusdew W (1898) Untersuchungen über die Entwicklung und Morphologie der menschlichen Uterusmuskulatur. Arch Gynäkol 55:325–409
- Kreitzer R (1871) Anatomische Untersuchungen über die Muskulatur der nichtschwangeren Gebärmutter. St. Petersburger Medizinische Zeitschrift. N. F. Bd. 2:113–135.
- Ramsey EM (1994) Anatomy of the human uterus. In: The uterus, Chard T, Grudzinskas G (eds) Oxf Rev Hum Reprod, pp 18–40
- Aguilar HN, Mitchell BF (2010) Physiological pathways and molecular mechanism regulating uterine contractility. Hum Reprod Update 16:725–744
- Taylor AH, Habiba M (2016) The myometrium in health and disease. In: Habiba M, Benagiano G (eds) Uterine adenomyosis Springer, New York, p 71
- Moen MH (1991) Is a long period without childbirth a risk factor for developing endometriosis? Hum Reprod 6:1404–1407
- Moen MH, Muus KM (1991) Endometriosis in pregnant and non-pregnant women at tubal sterilization. Hum Reprod 6:699
- Goerttler K (1930) Die Architektur der Muskelwand des menschlichen Uterus und ihre funktionelle Bedeutung Gegenbaurs morph Jb 65:45–128
- Dunbar RIM, Shultz S (2017) Why are there so many explanations for primate brain evolution? Philos Trans R Soc B 372:20160244. https://doi.org/10.1098/rstb.230816.0244
- Smith TD, DeLeon VB, Vinyard CJ, Young JW (2020) The newborn primate body form: phylogenetic and life-history influences.

- In: Skeletal anatomy of the primate newborn. Cambridge University Press, Cambridge
- 126. Meredith RW, Janecka JE, Gatesy J, Ryder OA, Fisher CA, Teeling EC, Goodbla A, Elzirik E, Simao TLL, Murphy WJ et al (2011) Impacts of the cretaceous terrestrial revolution and KPg extinction on mammal diversification. Science 334(6055):521–524
- Arghibals JD, Deutschman DH (2001) Quantitative analysis of the timing of the origin and diversification of extant placental orders. J Mammal Evol 8:107–124
- 128. Murphy WJ, Eizirik E, O'Brian SJ, Madsen O, Scally M, Douady DJ, Teelin E, Ryder OA, Stanhope MJ, de Jong WW, Springer MS (2001) Resolution of the early placental mammal radiation using Bayesian phylogenetics. Science 294:3249–3351
- 129. Ji Q, Luo Z-X, Yuan C-X, Wible JR, Zhang J-P, Georgi JA (2002) The earliest eutherian mammal. Nature 4176:816–822
- Springer MS, Murphy WJ, Eiziril E, O'Brian SJ (2003) Placental mammal diversification and the Cretaceous-Tertiary boundary. PNAS 100:1056–1061
- 131. Springer MS, Fley NM, Brady PL, Gatesy J, Murphy WJ (2019) Evolutionary models for the diversification of placental mammals across the KPg boundary. Front Genet 10:1241. https://doi. org/10.3389/fgene.2019.01241.eCollection2019
- Kirk EC (2006) Visual influences on primate encephalization. J Hum Evol 51:76–90
- 133. Jablonski NG (2003) The evolution of the Tarsii niche. In: Wright PC, Simons EL, Gursky S (eds) Tarsiers past, present and future. Rutgers University Press, London, pp 35–49
- Collins CE, Hendrickson A, Kaas JH (2005) Overview of the visual system of Tarsius. Anat Rec Part A 287A:1013–1025
- Chaimanee Y, Lebrun R, Yamee C, Jaeger J-J (2011) A new middle Miocene tarsier from Thailand and the reconstruction of its orbital morphology using a geometric-morphometric method. Proc R Soc B 278:1956–1963
- Knobil E (1974) On the control of gonadotropin secretion in the rhesus monkey. Rec Progr Hormone Res 30:1–46
- Belchetz PE, Plant TM, Nakai Y, Keogh EJ, Knobil E (1978) hypophyseal responses to continuous and intermittent delivery of hypothalamic gonadotropin-releasing hormone. Science 202:631–632
- 138. Nakai Y, Plant TM, Hess DL, Keogh EJ, Knobil E (1978) on the sites of the negative and positive feedback actions of estradiol in the control of gonadotropin secretion in the rhesus monkey. Endocrinology 102:1008–1014
- Leyendecker G (1979) The pathophysiology of hypothalamic ovarian failure. Diagnostic and therapeutical considerations. Eur J Obstet Gynecol Reprod Biol 9:175–186
- Leyendecker G, Struve T, Plotz EJ (1980) Induction of ovulation with chronic intermittent (pulsatile) administration LH-RH in women with hypothalamic and hyperprolactinemic amenorrhea. Arch Gynecol 229:177–190
- 141. Leyendecker G, Wildt L, Hansmann M (1980) Pregnancies following chronic intermittent (pulsatile) administration of Gn-RH by means of a portable pump ("ZYKLOMAT")-a new approach to the treatment of infertility in hypothalamic amenorrhea. J Clin Endocr Metab 51:1214–1216
- 142. Knobil E, Plant TM, Wildt L, Belchetz TE, Marshall G (1980) Control of the rhesus monkey menstrual cycle: permissive role of hypothalamic gonadotropin releasing-hormone. Science 207:1371–1373
- Wildt L, Marshall G, Knobil E (1980) Experimental induction of puberty in the infantile female rhesus monkey. Science 207:1373–1375
- 144. Condon JC, Jeyasuria P, Faust JM, Wilson JW, Mendelson CR (2003) A decline in the levels of progesterone receptor coactivators in the pregnant uterus at term may antagonize progesterone



- receptor function and contribute to the initiation of parturition. PNAS 100:9518-9523
- Dunsworth HM, Warrener AG, Deacon T, Ellison PT, Pontzer H (2012) Metabolic hypothesis for human altriciality. PNAS 109:38. https://doi.org/10.1073/pnas.1205282109
- 146. Williams KC, Renthal NE, Condon JC, Gerard RD, Mendelson CR (2012) MicroRNA-200a serves a key role in the decline of progesterone receptor function leading to term and preterm labor. PNAS 109:7529–7534
- 147. Hellman KM, Kuhn CS, Tu FF, Dillane CE, Shlobin NA, Senapati S, Zhou X, Li W, Prasad PV (2018) Cine MRI during spontaneous cramps in women with menstrual pain. Am J Obstet Gynecol 218:506.e1-506.e8
- 148. Wilson L, Kurzrok R (1938) Studies on the motility of the human uterus in vivo. Endocrinology 23:79–86
- 149. Chapron C, Souza C, Borghese B, Lafay-Pillet MC, Santulli P, Bijaoui G, Goffinet F, de Ziegler D (2011) Oral contraceptives and endometriosis: the past use of oral contraceptives for treating severe primary dysmenorrhea is associated with endometriosis, especially deep infiltrating endometriosis. Hum Reprod 26:2028–2035
- Kunz G, Herbertz M, Beil D, Huppert P, Leyendecker G (2007) Adenomyosis as a disorder of the early and late human reproductive period. Reprod Biomed 15:681–685
- Peters H (1977) The human ovary in childhood and early maturity. Eur J Obstet Gynecol Reprod Biol 9:137–144
- Leyendecker G, Wildt L (1983) Induction of ovulation with chronic intermittent (pulsatile) administration of Gn-RH in women with hypothalamic amenorrhea. Reproduction 69:397–409
- Marsh EE, Laufer MR (2005) Endometriosis in premenarcheal girls who do not have an obstructive anomaly. Fertil Steril 83:758–760
- 154. Ebert AD, Fuhr N, David M, Schneppel L, Papadopoulos T (2009) Histological confirmation of endometriosis in a 9-yearold girl suffering from unexplained cyclic pelvic pain since her eighth year of life. Gynecol Obstet Investig 67:158–161
- 155. Janssen EB, Rijkers AC, Hoppenbrouwers K, Meuleman C, D'Hooghe TM (2013) Prevalence of endometriosis diagnosed by laparoscopy in adolescents with dysmenorrhea or chronic pelvic pain: a systematic review. Hum Reprod Update 19:570–582
- Ober KG (1959) Ovar. In: Labhart A (ed) Klinik der Inneren Sekretion. Springer, Berlin
- Okkels H, Engle ET (1938) Studies on the finer structure of the uterine blood vessels of the macacus monkey. Acta Pathol Microbiol Scand 15:150–168
- 158. Bartelmez GW (1957) The form and the functions of the uterine blood vessels in the rhesus monkey. Carnegie Contrib Embryol 36:153–182
- Rogers PAW (1996) Structure and function of endometrial blood vessels. Hum Reprod Update 2:57–62
- 160. Reavey JJ, Walker C, Nicol M, Murray AA, Critchley HOD, Kershew LE, Maybin JA (2021) Markers of human endometrial hypoxia can be detected in vivo and ex vivo during physiological menstruation. Hum Reprod 36:941–950
- 161. Kunz G, Noe M, Herbertz M, Leyendecker G (1998) Uterine peristalsis during the follicular phase of the menstrual cycle. Effects of oestrogen, antioestrogen and oxytocin. Hum Reprod Update 4:647–654
- 162. Guo S-W, Mao X, Ma Q, Liu X (2013) Dysmenorrhea and its severity are associated with increased contractility and overexpression of oxytocin receptor (OTR) in women with symptomatic adenomyosis. Fertil Steril 99:231–240
- Huang M, Li X, Guo P, Yu Z, Xu Y, Wei Z (2017) The abnormal expression of oxytocin receptors in the uterine junctional zone

- in women with endometriosis. Reprod Biol Endocrinol 15(1):1. https://doi.org/10.1186/s12958-016-0220-7
- Bird CC, McElin TW, Manalo-Estrella P (1972) The elusive adenomyosis of the uterus—revisited. Am J Obstet Gynecol 112:583–593
- 165. Brosens JJ, De Souza NM, Barker FG, Paraschos T, Winston RLM (1995) Endovaginal ultrasonography in the diagnosis of adenomyosis uteri: identification of the predictive characteristics. Br J Obstet Gynaecol 102:471–474
- Bird CC, Willis RA (1965) The production of smooth muscle by the endometrial stroma of the adult human uterus. J Path Bact 90:75–81
- Sitzenfrey (1909) Miliare submuköse Myome, auf dem Boden einer Adenometritis entstanden. Gynäk. Rundschau 1/3, 13:469–472
- Frankl O (1913) Zur Kenntnis der Adenomyosis uteri. Zbl Gynäk 37:907–911
- Frankl O (1925) Adenomyosis uteri. Am J Obstet Gynecol 10:680–684
- 170. Ferenczy A (1998) Pathophysiology of adenomyosis. Hum Reprod Update 4:312–322
- Reinhold C, Tafazoli F, Wang L (1998) Imaging features of adenomyosis. Hum Reprod Update 4:337–349
- 172. Ridley JH (1968) The histogenesis of endometriosis. Obstet Gynec Surv 23:1–35
- Parazzini F, Vercellini P, Panazza S, Chatenoud L, Oldani S, Crosignani PG (1997) Risk factors for adenomyosis. Hum Reprod 12:1275–1279
- 174. Hricak H, Alpers C, Crooks LE, Sheldon PE (1983) Magnetic resonance imaging of the female pelvis: initial experience. Am J Radiol 141:119–1128
- 175. Brown HK, Stoll BS, Nicosia SV, Fiorica JV, Hambley PS, Clarke LP, Silbiger ML (1991) Uterine junctional zone: correlation between histologic findings and MR imaging. Radiology 179:409–413
- 176. Kang S, Turner DA, Foster GS, Rapoport IM, Spencer SA, Wang JZ (1996) Adenomyosis: specificity of 5 mm as the maximum normal uterine junctional zone thickness in MRI. AJR 166:1145–1150
- 177. Bazot M, Cortez A, Durai E, Rouger J, Chopier J, Antoine J-M, Uzan S (2001) Ultrasonography compared with magnetic resonance imaging for the diagnosis of adenomyosis: correlation with histopathology. Hum Reprod 16:24276–32433
- Agostinho L, Cruiz R, Osorio F, Alves J, Setubal A, Guerra A (2017) MRI for adenomyosis: a pictorial review. Insights Imaging 8:549–556
- 179. Schwalm H, Dubrauszky V (1966) The structure of the musculature of the human uterus—muscles and connective tissue. Am J Obstet Gynecol 94:391–404
- Brosens JJ, Barker FG, de Souza NM (1998) Myometrial zonal differentiation and junctional zone hyperplasia in the non-pregnant uterus. Hum Reprod Update 4:496–502
- 181. Mirzatoni A, Spence RD, Naranjo KC, Saldanha CJ, Schlinger BAJ (2010) Injury-induced regulation of steroidogenic gene expression in the cerebellum. Neurotrauma 27:1875–1882
- 182. Dotan I, Werner L, Vigodman S, Weiss S, Brazowski E, Maharshak N, Chen O, Tulchinsky H, Halpern Z, Guzner-Gur H (2010) CXCL12 is a constitutive and inflammatory chemokine in the intestinal immune system. Inflam Bowel Dis 16:583–592
- 183. Koning JJ, Kooij G, de Vrie HE, Nolte MA, Mebius RE (2013) Mesenchymal stem cells are mobilized from the bone marrow during inflammation. Front Immunol 4:49
- 184. Zraggen S, Huggenberger R, Kerl K, Detmar M (2014) An important role of the SDF-1/CXCR4 axis in chronic skin inflammation.



- PLoS One. 9(4):e93665. https://doi.org/10.1371/journal.pone. 0093665.eCollection2014
- 185. Zhang LX, Shen LL, Ge SH, Wang LM, Yu XJ, Xu QC, Yang PS, Yang CZ (2015) Systemic BMSC homing in the regeneration of pulp-like tissue and the enhancing effect of stromal cell-derived factor-1 on BMSC homing. Int J Clin Exp Pathol 8:10261–10271
- Thurairaja K, Broadhead ML, Balogh ZJ (2017) Trauma and stem cells: biology and potential therapeutic implications. Int J Mol Sci 18:577
- 187. Wang X, Mamillapalli R, Mutlu L, Du H, Taylor HS (2015) Chemoattraction of bone marrow-derived stem cells towards human endometrial stromal cells is mediated by estradiol regulated CXCL12 and CXCR4 expression. Stem Cell Res 15:14–22
- Janssens R, Struyf S, Proost P (2017) The unique structural and functional features of CXCL12. Cell Mol Immunol 15:299–311
- Garbern JC, Mummetry CL, Lee RT (2013) Model systems for cardiovascular regenerative biology. Cold Spring Harb Perspect Med 3(4):a014019
- Ibrahim MG, Chiantera V, Frangini S, Younes S, Köhler C, Taube ET, Plendl J, Mechsner S (2015) Ultramicro-trauma in the endometrial-myometrial junctional zone and pale cell migration in adenomyosis. Fertil Steril 104:1475–1483
- Gui Y, Zhang J, Yuan L, Lessey BA (1999) Regulation of HOXA-10 and its expression in normal and abnormal Endometrium. Mol Hum Reprod 5:866–873
- Arnold LL, Ascher SM, Schruefer JJ, Simon JA (1995) The nonsurgical diagnosis of adenomyosis. Obstet Gynecol 86:461–465
- Gordts S, Campo R, Brosens I (2014) Hysteroscopic diagnosis and excision of myometrial cystic adenomyosis. Gynecol Surg 11:273–278
- Lervy G, Dehaene A, Laurent N, Lernout M, Collinetz P, Lucot J-P, Lions C, Poncelet E (2013) An update on adenomyosis. Diagn Interv Imaging 94:3–25
- Decter D, Arbib N, Markovits H, Seidman DS, Eisenberg VH (2021) Sonographic signs of adenomyosis in women with endometriosis are associated with infertility. J Clin Med 10:2355. https://doi.org/10.3390/jcm10112355
- 196. Kishi Y, Suginami H, Kuramori R, Yabuta M, Suginami R, Tanigushi F (2012) Four subtypes of adenomyosis assessed by magnetic resonance imaging and their specification. Am J Obstet Gynecol 207:114.e1–7
- 197. Masuda H, Schwab KE, Filby CE, Tan CSC, Tsaltas J, Weston GC, Gargett CE (2021) Endometrial stem/and progenitor cells in menstrual blood and peritoneal fluid with and without endometriosis. Reprod Biomed Online 43:3–13
- Bourdon M, Santulli P, Oliviera J, Marcellin L, Maignien C, Melka L, Bordonne C, Millisher A-E, Plu-Bureau G, Cormier J, Chapron C (2020) Focal adenomyosis is associated with primary infertility. Fertil Steril 114:1271–1276
- Laschke MW, Giebels C, Nickels RM, Scheuer C, Menger MD (2010) Endothelial progenitor cells contribute to the vascularization of endometriotic lesions. Am J Pathol 178:442–450
- Cousins FL, Pandoy R, Jin S, Gargett CE (2021) The elusive epithelial stem/progenitor cells. Front Cell Dev Biol 9:640319. https://doi.org/10.3389/fcell.2021.640319
- Pick L (1899) Die Adenomyome der Leistengegend und des hinteren Scheidengewölbes, ihr Stellung zu den paraoophoralen Adenomyomen der Uterus- und Tubenwandung v. Recklinghausen's. Arch Gynecol 57:461–509
- 202. Mechsner S, Weichbrodt M, Riedlinger WF, Bartley J, Kaufmann AM, Schneider A, Köhler (2008) Estrogen and progestogen receptor positive endometriotic lesions and disseminated cells in pelvic sentinel lymph nodes of patients with deep infiltrating rectovaginal endometriosis: a pilot study. Hum Reprod 23(10):2202–2209. https://doi.org/10.1093/humrep/den259 (Epub 2008 Jul 16)

- Foster DC, Stern JL, Buscema J, Rock JA, Woodruff JD (1981)
 Pleural and parenchymal pulmonary endometriosis. Obstet Gynecol 58:442556
- Bennett GL, Slywotzky CM, Giovaniello G (2002) Gynecologic causes of acute pelvic pain: spectrum of CT findings. Radiographics 22:785–801
- 205. Cecarroni M, Roviglione G, Rosenberg P, Pesci A, Clarizia R, Bruni F, Zardini C, Ruffo G, Olacci A, Crippa S, Minelli L (2012) Pericardial, pleural and diaphragmatic endometriosis in association with pelvic peritoneal and bowel endometriosis: a case report and review of the literature. Videosurgery 7:122–131
- Emre A, Akbulut S, Yilmaz M, Bozdag Z (2013) An unusual cause of acute appendicitis: appendiceal endometriosis. Int J Surg Case Rep 4:54–57
- Cornillie FJ, Oosterlynck D, Lauweryns JM, Koninckx P (1990)
 Deeply infiltrating pelvic endometriosis: histology and clinical significance. Fertil Steril 53:978–983
- Gordts S, Koninckx P, Brosens I (2017) Pathogenesis of deep endometriosis. Fertil Steril 108:872–885
- D'Alterio MN, D'Ancona G, Raslan M, Tionelli R, Daniilidis A, Angioni S (2020) Management challenges of deep infiltrating endometriosis. Int J Fertil Steril 15:88–94
- Koninckx PR, Ussia A, Adamyan LV, Wattiez A, Donnez J (2012) Deep endometriosis: definition, diagnosis, and treatment. Fertil Steril 98(3):564–571
- 211. Haas D, Shebl O, Shamiyeh A, Oppelt P (2012) The r ASRM score and the Enzian classification for endometriosis: their strength and weakness. Acta Obstet Gynecol Scand 92:3–7
- 212. Keckstein J, Saridogan E, Ulrich UA, Sillem M, Oppelt P, Schweppe KW, Krentel H, Janscheck E, Exacoustos C, Maslzoni M, Mueller M, Roman H, Condous G, Forman A, Jansen FW, Bokor A, Simedrea V, Hudelist G (2021) The #Enzian classification: a comprehensive non-invasive and surgical description system for endometriosis. Acta Obstet Gynecol Scand 100:1165–12175
- 213. Hudelist G, Montanari E, Salama M, Dauser B, Nemeth Z, Keckstein J (2021) Comparison between sonography-based and surgical extent of deep endometriosis using the Enzian Classification—a prospective diagnostic accuracy study. J Minim Invasive Gynecol 28:1643–1649. https://doi.org/10.1060/j.jmig.2021.02.009
- 214. Takayama K, Zeitoun K, Gunby RT, Sasano H, Carr BR, Bulun SE (1998) Treatment of severe postmenopausal endometriosis with an aromatase inhibitor. Fertil Steril 69:709–713
- Adamson GD, Pasta DJ (1994) Surgical treatment of endometriosis-associated infertility: analysis compared with survival analysis. Am J Obstet Gynecol 171:1488–1505
- Marcoux S, Maheux R, Berube S (1997) Laparoscopic surgery in infertile women with minimal or mild endometriosis. Canadian Collaborative Group on Endometriosis. N Engl J Med 337:217–222
- Rickes D, Nickel I, Kropf S, Kleinstein J (2002) Increased pregnancy rates after ultralong postoperative therapy with gonadotropin-releasing hormone analogs in patients with endometriosis. Fertil Steril 78(4):757–762
- 218. Evans-Hoecker E, Lessey BA, Jeong JW, Savaris RF, Palomino WA, Yuan L, Schammel DP, Young SL (2016) Endometrial BCL6 overexpression in eutopic endometrium of women with endometriosis. Rep Sci 23:1234–1241
- 219. Almquist LD, Likes CE, Stone B, Brown KR, Savaris R, Forstein DA, Miller PB, Lessey BA (2017) Endometrial BCL6 testing for the prediction of in vitro fertilization outcomes: a cohort study. Fertil Steril 108:1063–1069
- 220. Fox CW, Savaris R, Jeong J-W, Kim TH, Miller PB, Likes CE, Schammel DP, Young SL, Lessey BA (2019) Unexplained recurrent pregnancy loss and unexplained infertility: twins in



- disguise. Hum Reprod Open. https://doi.org/10.1093/hropen/hozo21
- 221. Afshar Y, Hastings J, Roqueiro D, Jeong J-W, Giudice LC, Fazleabas AT (2013) Changes in eutopic endometrial gene expression during the progression of experimental endometriosis in the baboon, *Papaqio Anubis*. Biol Reprod 88(2):44
- Slayden OD (2013) Induced endometriosis in nonhuman primates. Biol Reprod 88(43):1–2
- 223. Li F, Alderman MH III, Tal A, Mamillapalli R, Coolidge A, Hufnagel D, Wang Z, Neisani E, Gidicsin S, Krikun G, Taylor HS (2018) Hematogenous dissemination of mesenchymal stem cells from endometriosis. Stem Cells 36:881–890
- 224. Agic A, Xu H, Finas D, Banz C, Diedrich K, Hornung D (2006) Is endometriosis associated with systemic subclinical inflammation? Gynecol Obstet Investig 62:139–147
- Greaves E, Temp J, Esnat-Zufiurre A, Mechsner S, Home AW, Saunders PTK (2015) Estradiol is a critical mediator of macrophage-nerve cross talk in peritoneal endometriosis. Am J Pathol 185:2286–2297

- Liang Y, Xie H, Wu J, Liu D, Yao S (2018) Villainous role of estrogen in macrophage-nerve interaction in endometriosis. Reprod Biol Endocrinol 16:122–133
- 227. Leyendecker G, Hinckers K, Nocke W, Plotz EJ (1975) LH, FSH and ovarian steroids in serum during normal menstrual cycles and cycles with corpus luteum insufficiency in the human female (German). Arch Gynecol Obstet 218:47–64
- 228. Padykula HA, Coles LG, Okulicz WC, Rapaport SI, Mc Cracken JA, King NW Jr, Longcope C, Kaiserman-Abramof IR (1989) The basalis of the primate endometrium: a bifunctional germinal compartment. Biol Reprod 40:681–690

Publisher's Note Springer Nature remains neutral with regard to jurisdictional claims in published maps and institutional affiliations.

Authors and Affiliations

Gerhard Leyendecker¹ · Ludwig Wildt² · Matthias W. Laschke³ · Gerhard Mall⁴

Ludwig Wildt ludwig.wildt@i-med.ac.at

Matthias W. Laschke matthias.laschke@uks.eu

- Dieburger Straße 209, 64287 Darmstadt, Germany
- Sistranser Straße 188, 6072 Lans, Austria

- ³ Institut für Klinisch-Experimentelle Chirurgie, Universität des Saarlandes, 66421 Homburg, Germany
- Wiesenbacher Str. 10, 69151 Neckargemünd, Germany

